

LOWER EXTREMITY STUDY (DEEP VENOUS THROMBUS)

Evaluating the femoral region for an acute DVT

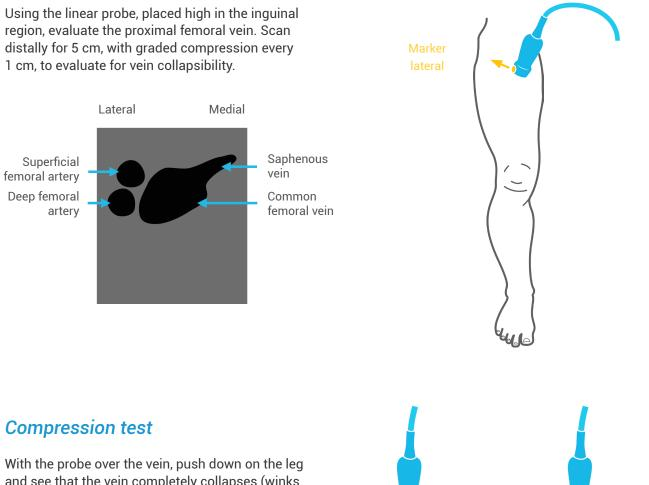

and see that the vein completely collapses (winks at you!). If it does not compress, or only partially compresses, with pressure, this is a positive study for an acute DVT.

